Systematic Review

DOI: https://dx.doi.org/10.18203/issn.2455-4529.IntJResDermatol20212554

Dermatologic manifestation of COVID-19: a systematic review

Annisa Alviariza*, Luh M. Budiani

Department of Dermato-Venereology, Sanjiwani Gianyar Regional Hospital, Bali, Indonesia

Received: 10 May 2021 Revised: 01 June 2021 Accepted: 02 June 2021

*Correspondence:

Dr. Annisa Alviariza,

E-mail: annisaalviariza@gmail.com

Copyright: © the author(s), publisher and licensee Medip Academy. This is an open-access article distributed under the terms of the Creative Commons Attribution Non-Commercial License, which permits unrestricted non-commercial use, distribution, and reproduction in any medium, provided the original work is properly cited.

ABSTRACT

Severe acute respiratory syndrome coronavirus-2 (SARS-CoV-2) infections, causing disease known as COVID-19, has been associated with a myriad of symptoms, including dermatological ones. Despite there has been a consensus on pulmonary and systemic signs and symptoms of COVID-19, the same cannot be said of dermatological ones. We write in attempt to find a common theme of dermatological manifestations of COVID-19. We conducted literature searches from Medline databases as well as Google Scholar using keywords "cutaneous manifestations of COVID-19" and "dermatologic manifestations of COVID-19". We included case series in our pooled descriptive analysis to describe types of cutaneous eruptions, localizations, and associated symptoms among COVID-19 patients with confirmed real time-polymerase chain reaction (RT-PCR) results. We included 12 case series in our pooled analyses with 2 more analyzed separately due to non-comparable data presentations. The results identified common types of cutaneous eruptions associated with COVID-19 to be maculopapular rash, urticaria, vesicular rash, vascular rash. Eruptions tend to be localized on the trunks, with lesser frequency found on extremities, and eruptions are often accompanied by pruritus of varying intensity. These various eruptions are associated with two distinct pathological pathways, namely inflammation of skin tissues, causing inflammatory rashes, and hypercoagulable state which is associated with vascular rashes. Our literature review identified several common types of cutaneous eruptions associated with COVID-19 with different proposed pathophysiological mechanisms for inflammatory and vascular rashes. This review is limited by its data sources which includes only case series as well as the fact that at this stage in the pandemic, little biomolecular research has been conducted to definitively associate SARS-CoV-2 infection with cutaneous manifestations.

Keywords: COVID-19, SARS-CoV-2, Dermatologic manifestations, Cutaneous eruptions

INTRODUCTION

Since early 2020 the world is faced with a novel viral pandemic. Severe acute respiratory syndrome coronavirus-2 (SARS-CoV-2), a novel coronavirus strain related to previous novel coronaviruses such as severe acute respiratory syndrome (SARS) and Middle East respiratory syndrome (MERS), is currently infecting most of the world. As of the writing of this article, there has been 14.3 million confirmed cases of coronavirus disease of 2019 (COVID-19), disease caused by SARS-CoV-2 infection, with 600 thousand deaths.¹

Dermatologic manifestation of primarily nondermatologic viral infection has been previously described. As an example, hepatitis C, a virus that primarily infect the liver, has been known to manifest as pruritus, palmar erythema, and lichen planus.² However, previous coronavirus diseases, namely SARS and MERS, has no had widely reported cutaneous manifestation.³

Nevertheless, there has been reported cutaneous manifestations of COVID-19. A case series by Recalcati⁴ in a letter to editor was among the first that describe a cutaneous manifestation of COVID-19. In that particular

study, the manifestations include erythematous rash, urticaria, and vesicles with varying frequency. Since that first case series, further studies have reported similar manifestation, and other form of cutaneous manifestations, in COVD-19 patients around the world.

Cutaneous manifestation of COVID-19 remains an understudied and under-reported phenomenon. Nevertheless, dermatologists worldwide has reported more findings of cutaneous manifestation of COVID-19. This review attempted to summarize and interpret what is currently known of the phenomenon.

METHODS

We conducted literature review to describe types of cutaneous lesions and efflorescence associated with SARS-CoV-2 infection. For that objective, we conducted systematic search of literature in open public scientific databases including Medline and Google Scholar. Keywords used include "cutaneous manifestation of COVID-19" and "dermatologic manifestations of COVID-19". We include only case series studies and exclude all other study type. We conducted reference mining from all identified articles to find further articles that fulfil inclusion criteria. In the end, we selected for case series with comparable reported data which include patients with confirmed SARS-CoV-2 infection by real time-polymerase chain reaction (RT-PCR), description of efflorescence, localization, symptoms, and onset.

From included studies we mined data on number of patients with SARS-CoV-2 infection, as confirmed from RT-PCR. Data mined including number of patients, type of cutaneous lesions found, and other characteristics. Based on these mined data, we conducted pooled analyses of these studies. We review the data and interpret it based on other relevant evidences.

RESULTS

We identified 14 articles which fulfill our inclusion criteria detailed in Table 1, 12 of which showed comparable results and included in pooled analysis while 2 more were less comparable and analyzed separately. Most included articles described cases in Italy, with two studies in United States, and one study each describing cases in Russia, India, France, and Spain. Many of these articles does not describe exclusively confirmed SARS-CoV-2 infected patients, some also described suspected cases or cases with negative result for RT-PCR test for SARS-CoV-2. Some studies also described clinical manifestation in general, with dermatological manifestation being one subset of clinical manifestations described.

Few articles described the frequency of dermatological manifestation among general SARS-CoV-2 infected population. Recalcati et al was one that describe that among 88 patients with confirmed SARS-CoV-2 infection, 18 (20.4%) showed cutaneous manifestation.⁴ Similarly,

De Giorgi et al described that among 678 patients with confirmed SARS-CoV-2 infection, 53 (7.8%) with inflammatory cutaneous manifestations and 13 (1.9%) with vascular cutaneous manifestations.¹⁵

Types of cutaneous efflorescence

We included 151 confirmed SARS-CoV-2 infection cases in our pooled analysis as can be seen in Table 2. The most frequent form of cutaneous efflorescence found in COVID-19 patients was erythematous maculopapular rash or morbilliform rash which was found 76 (50.3%) patients. Other forms of cutaneous efflorescence found among confirmed SARS-CoV-2 infected patients included vesicle, pustule, or bullae which was found in 33 (21.9%) patients, urticaria, papulosquamous eruptions found in 25 (16.6%), and urticaria found in 23 (15.2%) patients.

Our pooled analysis found a number of vascular eruptions, including petechiae, purpura, vasculitis, and chilblain/pernio, which was found in 29 (19.2%) patients. Apart from the pooled analyses, Freeman et al found 46 cases of confirmed SARS-CoV-2 patients, out of 171 described in the study, with vascular various. ¹⁷ Another 23 cases of confirmed SARS-CoV-2 infection with pernio/chilblain was found by Freeman et al. ¹⁶

As can be noted from Table 2, the numbers do not add up to one hundred percent. This is due to the possibility that each case suffered more than one type of eruptions. This phenomenon is noted by Freeman et al which described that among 171 confirmed SARS-CoV-2 infections that exhibited cutaneous eruptions, 6 suffered multiple eruptions. ¹⁷

Localization

The most frequent localization for cutaneous efflorescence of SARS-CoV-2 infection was the trunk of the body. Ten out of twelve comparable studies provided data on lesion localizations with a total of 66 cases, as can be seen in Table 3. From these cases, 45 (68.2%) was found with lesions localized to the trunk of the body. Extremities, including arms and legs, was found in 21 (31.8%) of cases while lesion on hands, feet, and fingers/toes, was found in 4 (6.1%) of cases. Meanwhile 6 (9.1%) of cases experienced generalized lesions.

Freeman et al described a more detailed localizations of cutaneous lesions from 171 confirmed SARS-CoV-2 cases. The Broken down based on types of efflorescence, most lesions were predominantly found on the trunk. Lesions were found on chest, abdomen, and back of, respectively, 50%, 63%, and 61% of cases with maculopapular morbilliform lesions. Similar distribution, albeit lower, was found for urticaria and vesicular lesions. Meanwhile, chilblain lesions were found predominantly on the feet, with 84% of cases, rather than hands, with only 32% of cases.

In a marked difference from our pooled analyses, Freeman et al described significant amount of eruption localized on the head and face region. Face is the more predominant localization among the two with 21% of maculopapular rashes, 30% of urticaria, and 33% of vesicular rashes found on faces of the patients. Our pooled analyses found no description of cutaneous eruptions on the head and face region.

Associated symptoms

Six of the included studies described associated cutaneous symptoms associated with the eruption, including pruritus and pain.

From these studies, we included 124 cases in pooled analysis, as visible in Table 4, and identified that 72

(58.1%) of cases complained of pruritus while another 52 (41.9%) cases complained of pain or burning sensation of the lesion. Note that our pooled analysis does not describe the intensity of the symptoms which may vary. Marzano et al, for example, described his 22 cases with which suffered varicella-like vesicles to suffer mild pruritus.¹³

Freeman et al, meanwhile, varying associated symptoms based on type of eruptions suffered by the patients. ¹⁷ Pruritus was the predominant symptoms among patients which suffered morbilliform maculopapular rash and urticaria with 61% and 74% of cases respectively, while cases with chilblain mainly complained of pain or burning sensation with 71% of the cases. Patients with vesicular eruption, meanwhile, suffered both pruritus and pain with 72% suffered pruritus and 50% suffered pain or burning sensation.

Table 1: Characteristics of included studies.

Reference	Region/country	Number of cases	Reference no.
Sachdeva et al, 2020	Italy	3	5
Gianotti et al, 2020	Italy	3	6
Recalcati et al, 2020	Italy	18	4
Dalal et al, 2020	India	13	7
Potekaev et al, 2020	Russia	15	8
Tammaro et al, 2020	Italy	2	9
Bouaziz et al, 2020	France	14	10
Landa et al, 2020	Spain	3	11
Alramthan dan Aldaraji, 2020	Kuwait	2	12
Marzano et al, 2020	Italy	22	13
Diotallevi et al, 2020	Italy	3	14
De Giorgi et al, 2020	Italy	53	15
Freeman et al, 2020a	United States	23	16
Freeman et al, 2020b	United States	171	17

Table 2: Types of cutaneous manifestations of COVID-19.

Reference	Number of cases	Maculopapule/ morbiliform	Vesicle/p -ustule/ bullae	Urticaria	Papulos quama	Vascular
Sachdeva et al, 2020	3	2	1	0	0	0
Gianotti et al, 2020	3	3	0	0	0	0
Recalcati et al, 2020	18	14	1	3	0	0
Dalal et al, 2020	13	3	0	2	0	0
Potekaev et al, 2020	15	9	3	1	3	3
Tammaro et al, 2020	2	2	2	0	0	0
Bouaziz et al, 2020	14	4	2	1	7	0
Landa et al, 2020	3	0	0	0	3	0
Alramthan and Aldaraji, 2020	2	0	0	0	2	0
Marzano et al, 2020	22	0	22	0	0	22
Diotallevi et al, 2020	3	2	0	2	0	0
De Giorgi et al, 2020	53	37	2	14	13	0
Total	151	76	33	23	29	25

Table 3: Localizations of cutaneous eruptions in COVID-19 patients.

Reference	Number of cases	Trunk	Extremities (arms/legs)	Hands/feet	Generalized
Sachdeva et al, 2020	3	3	0	0	0
Gianotti et al, 2020	3	3	1	0	0
Dalal et al, 2020	13	9	2	0	3
Potekaev et al, 2020	15	6	8	3	1
Tammaro et al, 2020	2	2	0	0	0
Landa et al, 2020	3	0	3	0	0
Alramthan and Aldaraji, 2020	2	0	2	0	0
Marzano et al, 2020	22	22	4	0	0
Diotallevi et al, 2020	3	0	1	1	2
Total	66	45	21	4	6

Table 4: Distribution of onset and associated symptoms of cutaneous manifestations of COVID-19.

Reference	Number of cases	Associated symptoms	
	(associated symptoms)	Pruritus	Pain/burning
Sachdeva et al, 2020	3	1	2
Recalcati et al, 2020	18	8	10
Dalal et al, 2020	13	10	3
Potekaev et al, 2020	15	8	7
Marzano et al, 2020	22	22	0
De Giorgi et al, 2020	53	23	30
Total	124	72	52

DISCUSSION

There has been little to no systematic population-based research to study cutaneous eruption on SARS-CoV-2 infected patients. Most available literatures were case reports or case studies with varying number of reported cases and description detail. Some studies reporting dermatologic features of SARS-CoV-2 infections also included suspected cases or cases with negative SARS-CoV-2 RT-PCR results, meanwhile others failed to conduct diagnostic tests to exclude other infectious causes for the described cutaneous eruptions. With this situation, there has been no established studies to definitively link these eruptions to be caused by SARS-CoV-2 infection although some pathophysiologic mechanisms have been proposed. Nevertheless, our literature review has identified two major themes of discussions, namely the description of the major cutaneous manifestations of COVID-19 as well as its pathophysiologic mechanisms.

Describing types of eruption associated with COVID-19

Our review of literature identified several types of cutaneous eruption that has been thematically described to be associated with SARS-CoV-2 infection or COVID-19 which is summarized in Table 5. These includes maculopapular/morbilliform rash, varicella-like vesicular rash, and vasculitis or vascular rash.

Maculopapular or morbilliform rash with distribution predominantly on the trunk and upper extremities was

found to be the dominant form of cutaneous eruption found in COVID-19 patients, based on our pooled analyses. This is also compounded by similarly described papulosquamous eruptions, which may share similar process of formation with aforementioned maculopapular rash.

Table 5: Summary of cutaneous eruptions of COVID-19.

Cutaneous eruption	Type	
	Morbilliform rash	
Maculopapular rash	Papulosquamous rash	
	Plaque	
	Pityriasis rosea-like rash	
Urticaria	Urticaria	
Vesicular rash	Varicella-like rash	
	Bullae	
	Pustules	
Vascular rash	Petechiae	
	Purpura	
	Vasculitis	
	Chilblain-like rash	

Prevalence of similarly described rash has been previously described in reviews by Suchonwanit et al and Wollina et al. 18,19

Wollina et al further described the maculopapular rash in a spectrum from morbilliform rash to papulosquamous plaques or pityriasis rosea-like lesion, accompanied by pruritus. ¹⁹ This is similar to our findings.

Vesicular eruption, including bullae and pustule, was also frequently found among COVID-19 patients. Marzano et al described a cohort of 22 patients who all exhibited vesicopapular exanthema with age mostly in the adult to elderly range, with one exception of an 8-year old child. Wollina et al has noted that chickenpox-like vesicular eruption was found in 1% to 9% of confirmed SARS-CoV-2 infections. 19

Meanwhile, vascular eruptions among COVID-19 patients varied from petechiae and purpura to chilblain. Chilblain is particularly described among COVID-19 patients with a recent Spanish study reporting 19% of confirmed SARS-CoV-2 infection.²⁰ Chilblain is a lesion of particular interests with several studies focusing on describing chilblain-like lesions among children suspected of COVID-19.²¹⁻²³ However, these studies included both suspected cases and confirmed SARS-CoV-2 negative patients in their description, making it difficult to establish association of these lesions with exclusive SARS-CoV-2 infection as its etiology.

Pathophysiology of cutaneous eruptions in COVID-19

There are two pathologic mechanism suspected to play a role in cutaneous manifestations of COVID-19, each with differing types of cutaneous eruptions. The proposed mechanisms and its pathways to cutaneous eruptions can be seen in Figure 1.

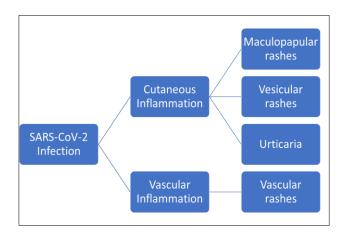

Figure 1: Summary of proposed pathophysiology of SARS-CoV-2 infection and its associated cutaneous eruptions.

The first suspected mechanism is an antibody mediated immune response against a pathogenic virus. It is suspected that cutaneous eruptions, especially inflammatory eruptions such as exanthems and vesicular rashes, to be caused by antibody-antigen reaction in or near dermatologic tissues.²⁴ It has been further demonstrated that SARS-CoV-2 entry factor, angiotensin converting enzyme-2 (ACE2), was found to be expressed in skin

tissue as well, mainly in keratinocytes and basal layer, probably contributing to local inflammation in those tissue in event of SARS-CoV-2 infection.²⁵

Meanwhile, this immune system and antibody mediated pathophysiology is found to be less likely mechanism for vascular eruptions of COVID-19, such as petechiae, purpura, and chilblain-like lesions. This premise was proposed by Mahieu et al who found no anti-SARS-CoV-2 antibodies on these lesions. ²⁶ As such, the second proposed mechanism come into play, which involved thrombosis and endothelial damage related to SARS-CoV-2 infection.

SARS-CoV-2 infection has been previously associated with hypercoagulable state, as evident by increasing risk of thromboembolism.²⁷ This hypercoagulable state, as well as formation of thromboembolism, may be associated with expression of ACE2 in endothelial tissues, mediating viral invasion of these tissues, causing damage through inflammation and viral activities.²⁸ This hypercoagulable state and thromboembolism are proposed to be associated with the process that manifested as vascular lesion on the skin. Vascular damages on superficial blood vessels near skin surfaces may be visible as vasculitis, petechiae, or purpura. Meanwhile, vascular blockage due thromboembolism may be associated with chilblain-like lesions associated with COVID-19.

CONCLUSION

Our literature review identified several common types of cutaneous eruptions associated with COVID-19 with different proposed pathophysiological mechanisms for inflammatory and vascular rashes. This review is limited by its data sources which includes only case series as well as the fact that at this stage in the pandemic, little biomolecular research has been conducted to definitively associate SARS-CoV-2 infection with cutaneous manifestations.

Recommendations

Data and materials were reviewed according to the availability, it may be limited compared to future literature which would have shed more light on the association between SARS-CoV-2 infections and cutaneous eruptions. Nevertheless, we identified several groups of cutaneous eruptions associated with COVID-19, namely maculopapular rash, urticaria, vesicular rash, and vascular rash. These different eruptions were proposed to be caused SARS-CoV-2 infection with different pathophysiological mechanisms, namely inflammation and hypercoagulable state. Inflammation near skin surfaces was associated with maculopapular rashes, urticaria, and vesicles while hypercoagulation of superficial blood vessels may manifest as petechiae, purpura, vasculitis, or chilblain. More studies needs to be conducted to definitively associate these various cutaneous eruptions with SARS-CoV-2.

Funding: No funding sources Conflict of interest: None declared Ethical approval: Not required

REFERENCES

- World Health Organization. 2020. WHO Coronavirus Disease (COVID-19) Dashboard. Available at: https://covid19.who.int/. Accessed on 25 January 2021.
- Azfar NA, Zaman T, Rashid T, Jahangir M. Cutaneous manifestations in patients of hepatitis C. J Pak Assoc Dermatol. 2016;18(3):138-43.
- 3. Gulati A, Pomeranz C, Qamar Z, Thomas S, Frisch D, George G, et al. A Comprehensive Review of Manifestations of Novel Coronaviruses in the Context of Deadly COVID-19 Global Pandemic. Am J Med Sci. 2020;360(1):5-34.
- 4. Recalcati S. Cutaneous manifestations in COVID-19: a first perspective. J Eur Acad Dermatol Venereol. 2020;34(5):212-3.
- Sachdeva M, Gianotti R, Shah M, Bradanini L, Tosi D, Veraldi S, Ziv M, Leshem E, Dodiuk-Gad RP. Cutaneous manifestations of COVID-19: Report of three cases and a review of literature. J Dermatol Sci. 2020;98(2):75-81.
- 6. Gianotti R, Zerbi P, Dodiuk-Gad RP. Clinical and histopathological study of skin dermatoses in patients affected by COVID-19 infection in the Northern part of Italy. J Dermatol Sci. 2020;98(2):141-3.
- 7. Dalal A, Jakhar D, Agarwal V, Beniwal R. Dermatological findings in SARS-CoV-2 positive patients: An observational study from North India. Dermatol Ther. 2020;33(6):e13849.
- 8. Potekaev NN, Zhukova OV, Protsenko DN, Demina OM, Khlystova EA, Bogin V. Clinical characteristics of dermatologic manifestations of COVID-19 infection: case series of 15 patients, review of literature, and proposed etiological classification. Int J Dermatol. 2020;59(8):1000-9.
- 9. Tammaro A, Adebanjo GAR, Parisella FR, Pezzuto A, Rello J. Cutaneous manifestations in COVID-19: the experiences of Barcelona and Rome. J Eur Acad Dermatol Venereol. 2020;34(7):306-7.
- 10. Bouaziz JD, Duong TA, Jachiet M, Velter C, Lestang P, Cassius C, et al. Vascular skin symptoms in COVID-19: a French observational study. J Eur Acad Dermatol Venereol. 2020;34(9):451-2.
- 11. Landa N, Mendieta-Eckert M, Fonda-Pascual P, Aguirre T. Chilblain-like lesions on feet and hands during the COVID-19 Pandemic. Int J Dermatol. 2020;59(6):739-43.
- 12. Alramthan A, Aldaraji W. Two cases of COVID-19 presenting with a clinical picture resembling chilblains: first report from the Middle East. Clin Exp Dermatol. 2020;45(6):746-8.
- 13. Marzano AV, Genovese G, Fabbrocini G, Pigatto P, Monfrecola G, Piraccini BM, et al. Varicella-like exanthem as a specific COVID-19-associated skin

- manifestation: Multicenter case series of 22 patients. J Am Acad Dermatol. 2020;83(1):280-5.
- Diotallevi F, Campanati A, Bianchelli T, Bobyr I, Luchetti MM, Marconi B, Martina E, Radi G, Offidani A. Skin involvement in SARS-CoV-2 infection: Case series. J Med Virol. 2020;92(11):2332-4.
- De Giorgi V, Recalcati S, Jia Z, Chong W, Ding R, Deng Y, Scarfi F, Venturi F, Trane L, Gori A, Silvestri F, Gao XH, Lotti T. Cutaneous manifestations related to coronavirus disease 2019 (COVID-19): A prospective study from China and Italy. J Am Acad Dermatol. 2020;83(2):674-5.
- Freeman EE, McMahon DE, Lipoff JB, Rosenbach M, Kovarik C, Takeshita J, et al. Pernio-like skin lesions associated with COVID-19: A case series of 318 patients from 8 countries. J Am Acad Dermatol. 2020;83(2):486-92.
- Freeman EE, McMahon DE, Lipoff JB, Rosenbach M, Kovarik C, Desai SR, et al. The spectrum of COVID-19-associated dermatologic manifestations: An international registry of 716 patients from 31 countries. J Am Acad Dermatol. 2020;83(4):1118-29.
- 18. Suchonwanit P, Leerunyakul K, Kositkuljorn C. Cutaneous manifestations in COVID-19: Lessons learned from current evidence. J Am Acad Dermatol. 2020;83(1):57-60.
- 19. Wollina U, Karadağ AS, Rowland-Payne C, Chiriac A, Lotti T. Cutaneous signs in COVID-19 patients: A review. Dermatol Ther. 2020;33(5):13549.
- 20. Galván Casas C, Català A, Carretero Hernández G, Rodríguez-Jiménez P, Fernández-Nieto D, Rodríguez-Villa Lario A, et al. Classification of the cutaneous manifestations of COVID-19: a rapid prospective nationwide consensus study in Spain with 375 cases. Br J Dermatol. 2020;183(1):71-7.
- Roca-Ginés J, Torres-Navarro I, Sánchez-Arráez J, Abril-Pérez C, Sabalza-Baztán O, Pardo-Granell S, et al. Assessment of Acute Acral Lesions in a Case Series of Children and Adolescents During the COVID-19 Pandemic. JAMA Dermatol. 2020;156(9):992-7.
- de Masson A, Bouaziz JD, Sulimovic L, Cassius C, Jachiet M, Ionescu MA, et al. Chilblains is a common cutaneous finding during the COVID-19 pandemic: A retrospective nationwide study from France. J Am Acad Dermatol. 2020;83(2):667-70.
- 23. Piccolo V, Neri I, Filippeschi C, Oranges T, Argenziano G, Battarra VC, et al. Chilblain-like lesions during COVID-19 epidemic: a preliminary study on 63 patients. J Eur Acad Dermatol Venereol. 2020;34(7):291-3.
- 24. Gupta S, Gupta N, Gupta N. 2020. Classification and pathophysiology of cutaneous manifestations of COVID-19. Int J Res. 2020;6(4):1.
- 25. Zhao Q, Fang X, Pang Z, Zhang B, Liu H, Zhang F. COVID-19 and cutaneous manifestations: a systematic review. J Eur Acad Dermatol Venereol. 2020;34(11):2505-10.

- 26. Mahieu R, Tillard L, Le Guillou-Guillemette H, Vinatier E, Jeannin P, Croué A, et al. No antibody response in acral cutaneous manifestations associated with COVID-19? J Eur Acad Dermatol Venereol. 2020;34(10):546-8.
- 27. Chen J, Wang X, Zhang S, Liu B, Wu X, Wang Y, et al. Findings of acute pulmonary embolism in COVID-19 patients. 2020.
- 28. Varga Z, Flammer AJ, Steiger P, Haberecker M, Andermatt R, Zinkernagel AS, et al. Endothelial cell

infection and endotheliitis in COVID-19. The Lancet. 2014;395(10234):1417-8.

Cite this article as: Alviariza A, Budiani LM. Dermatologic manifestation of COVID-19: a systematic review. Int J Res Dermatol 2021;7:565-71.